Les organes urinaires



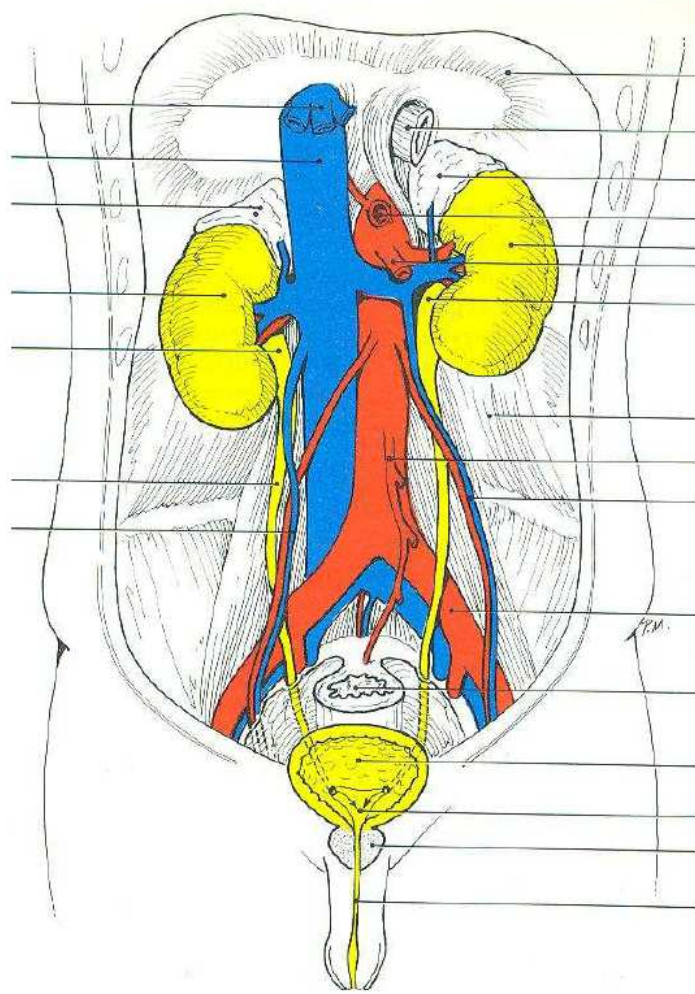

Rapports du rein



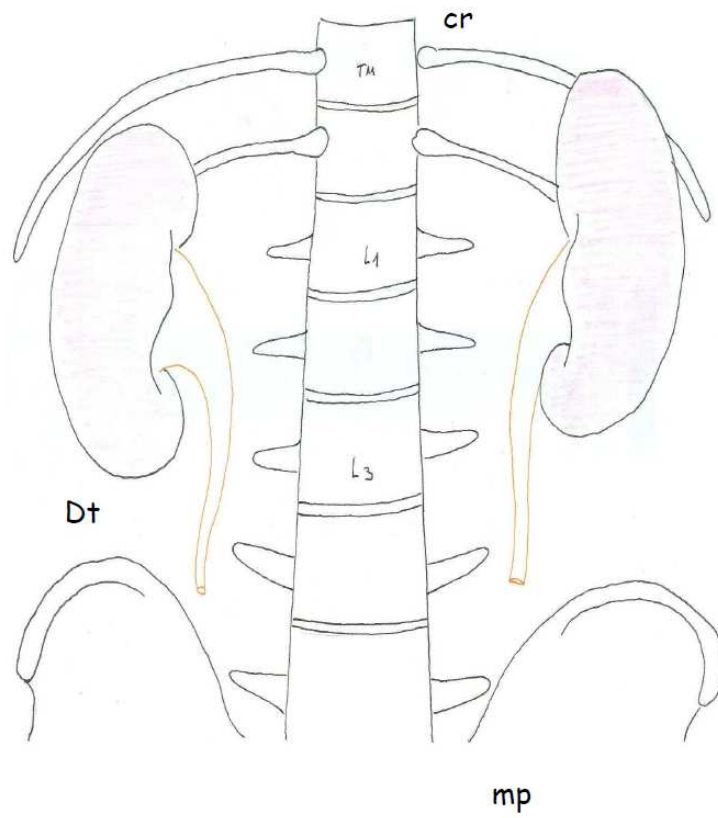

La loge rénale

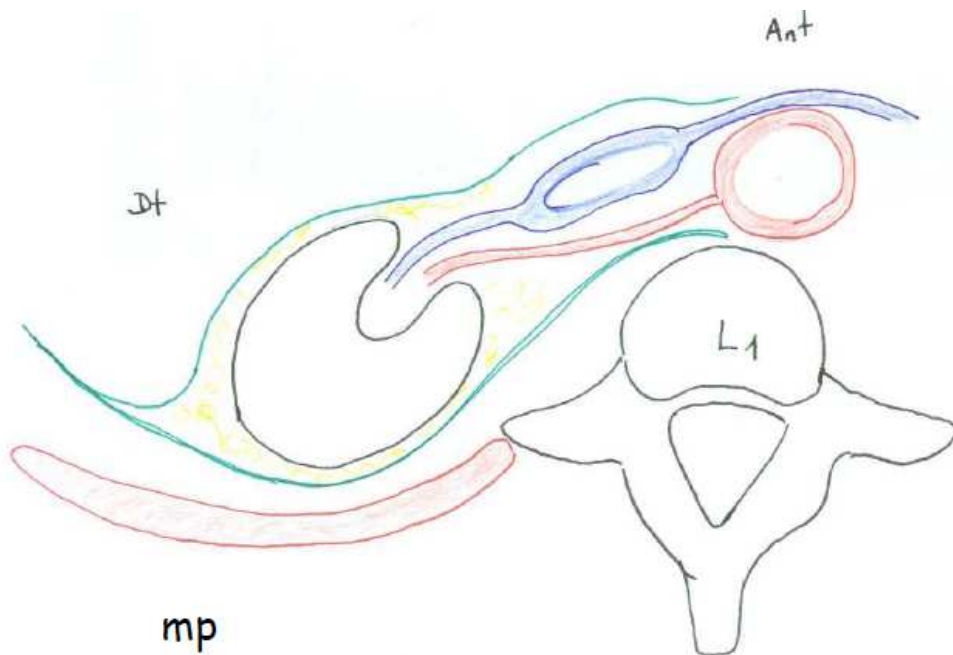

Rapports anatomiques du rein gauche

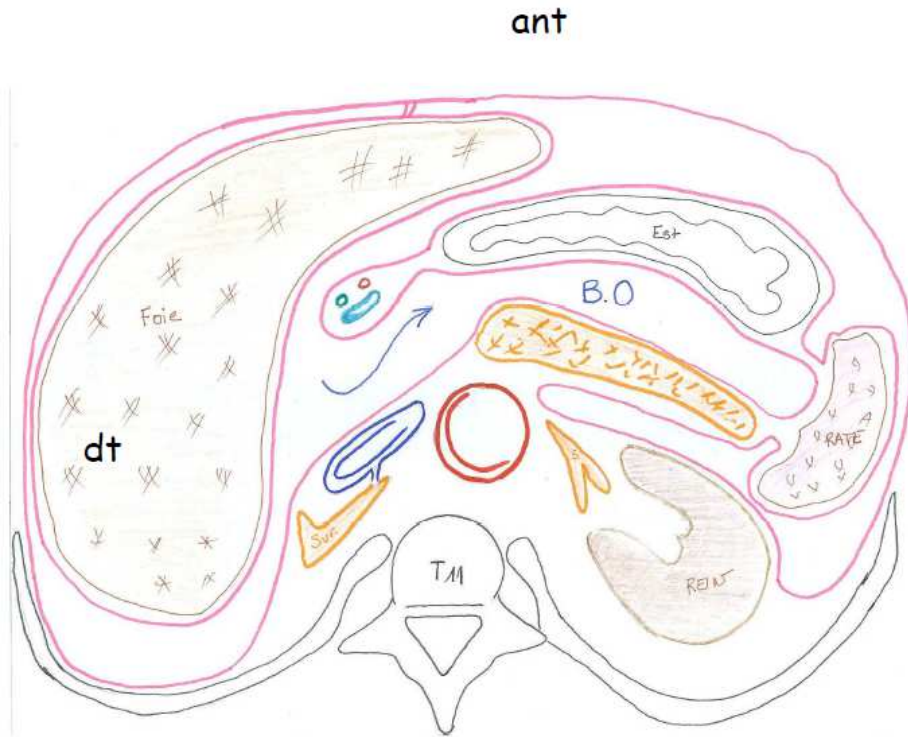

mp

Rapports anatomiques du rein droit



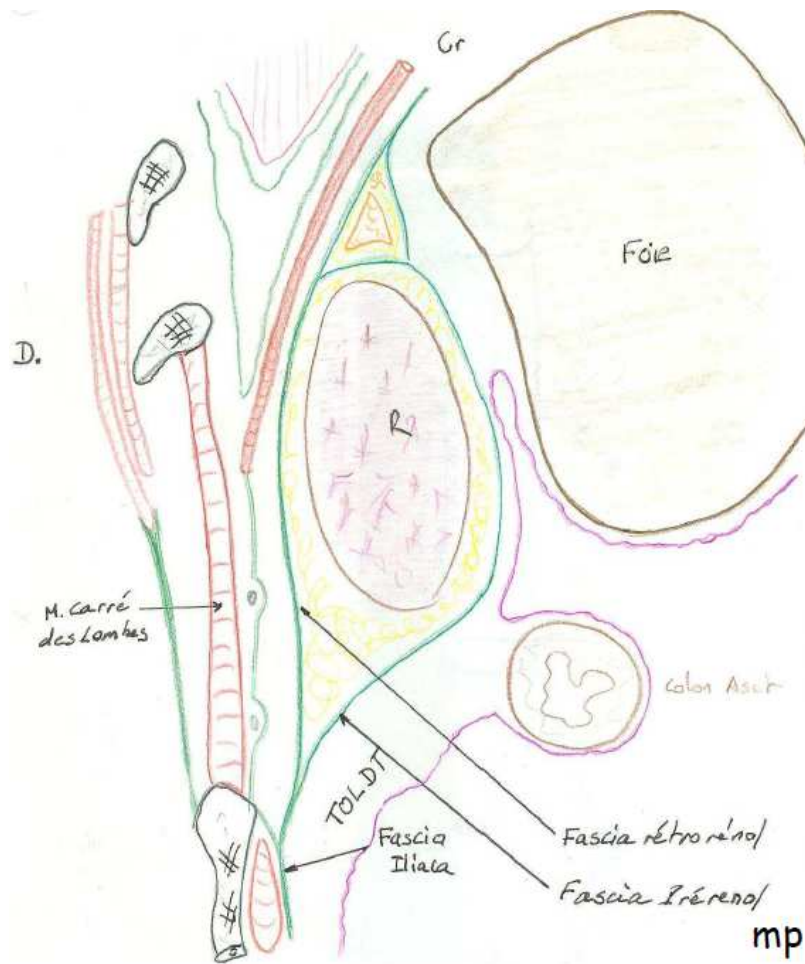

Les urètres



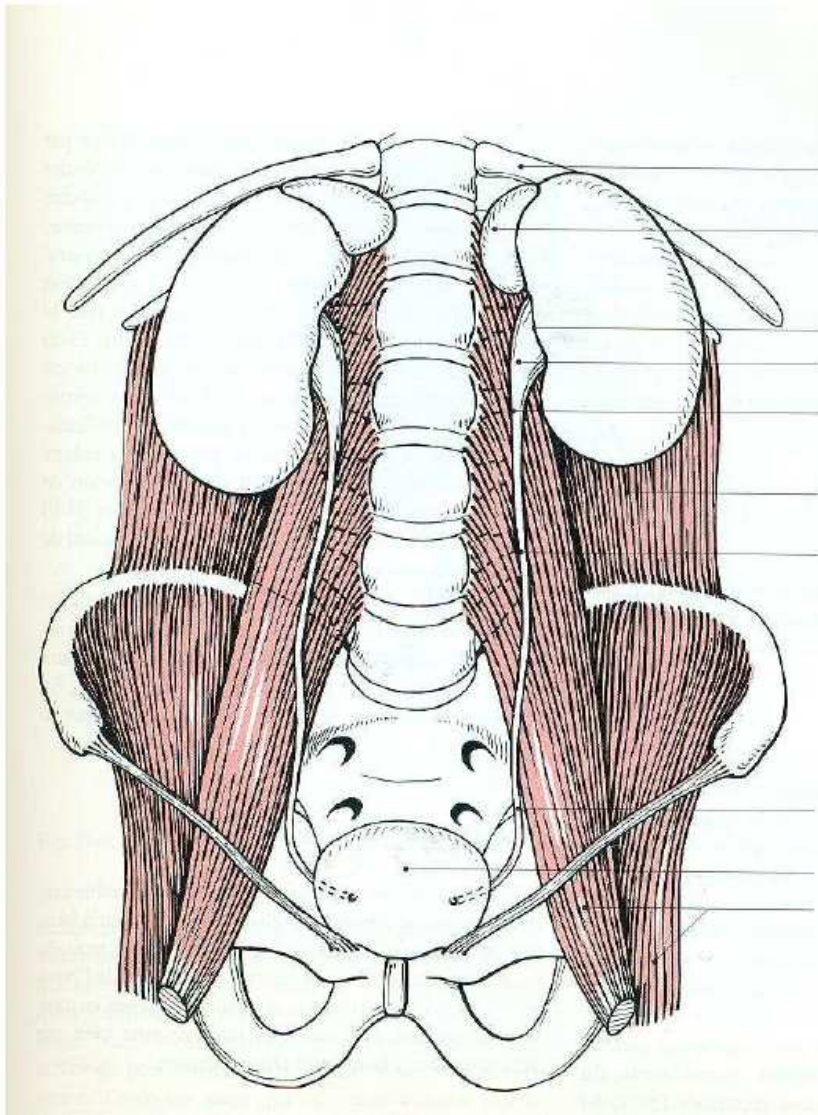

Portion pelvienne de l'urètre chez l'homme



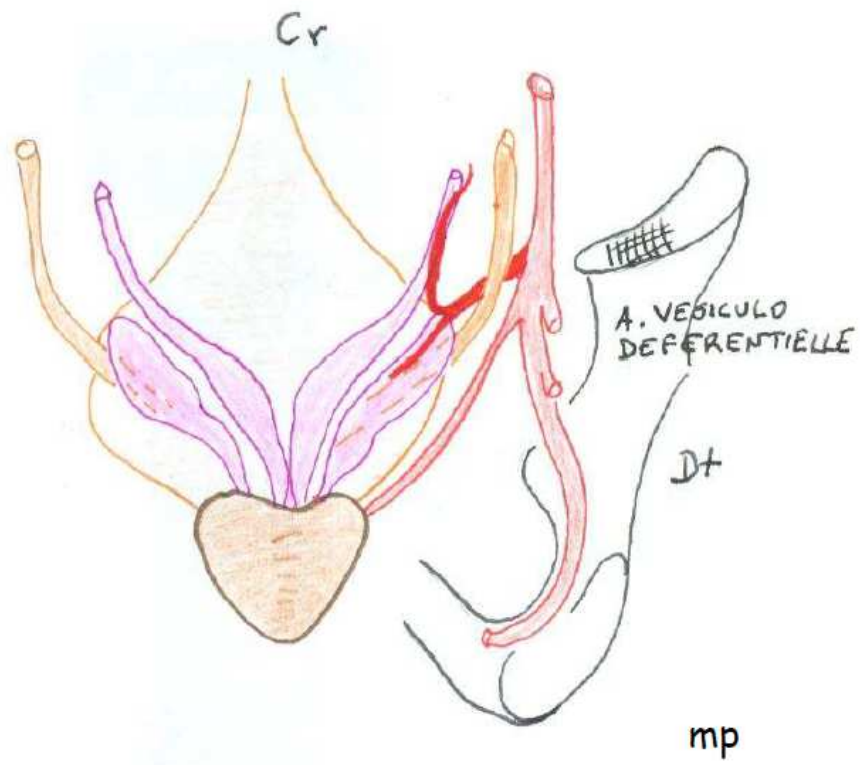

Portion pelvienne de l'urètre chez la femme



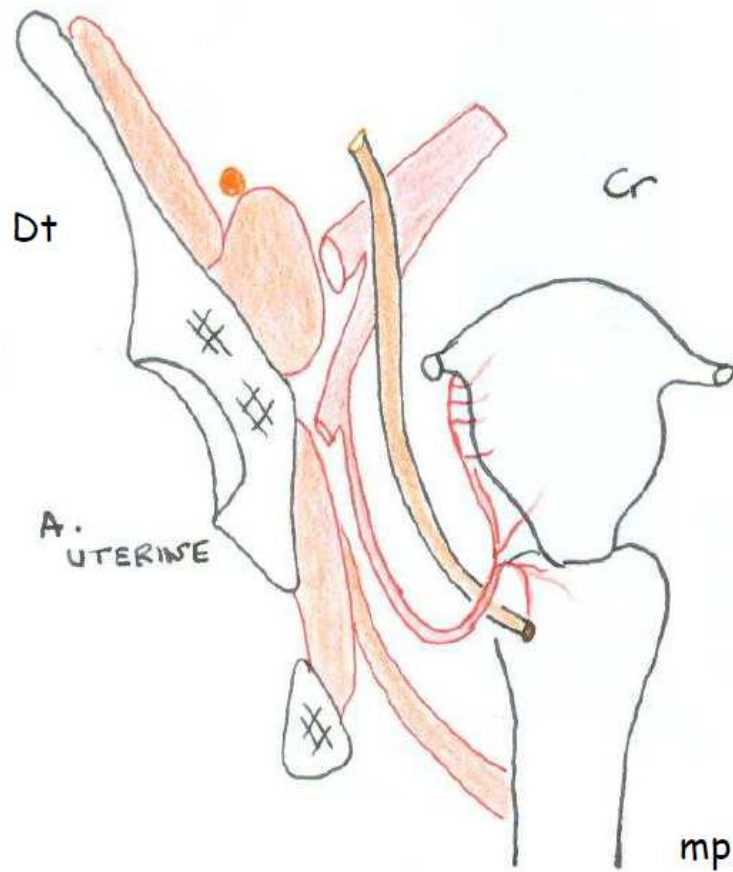

La vessie



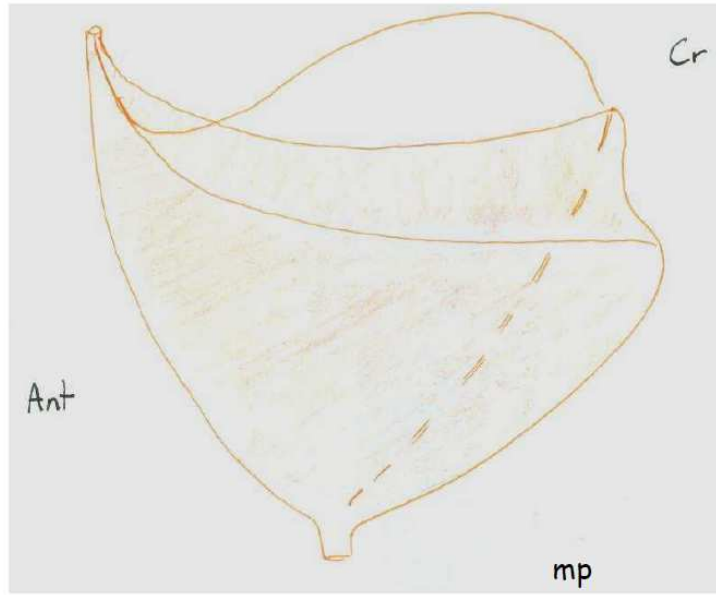

Configuration interne de la vessie



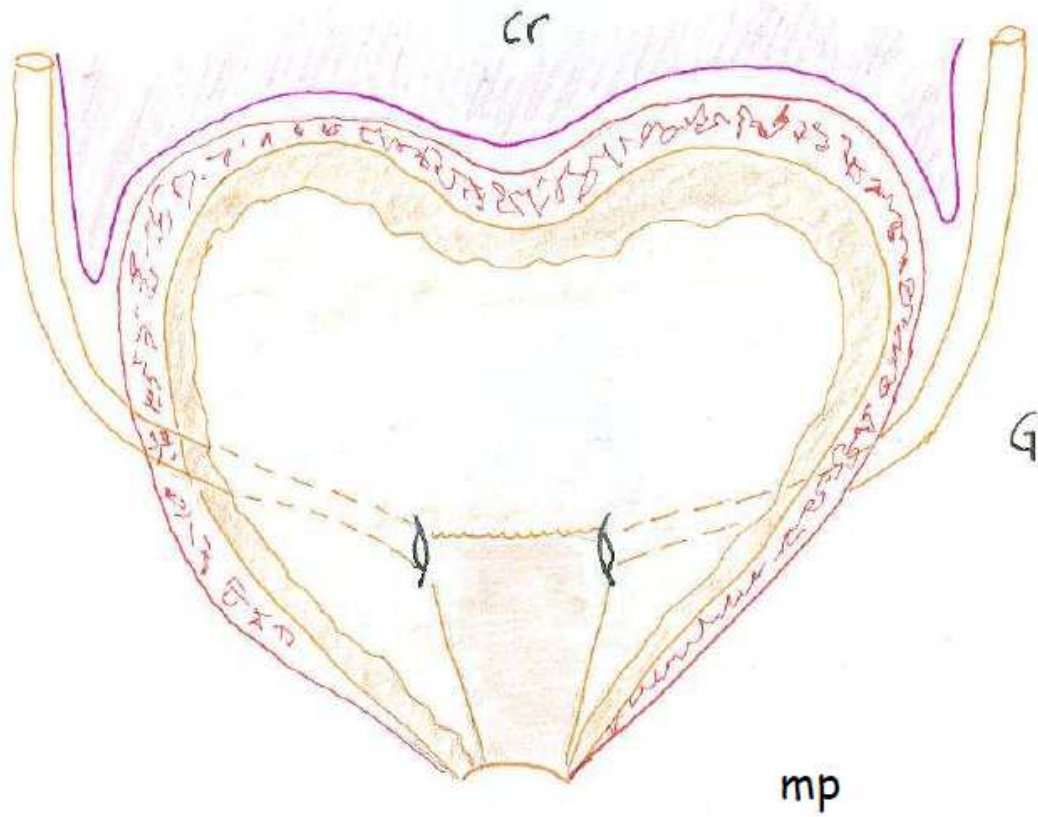

Rapports anatomiques de la vessie chez la femme



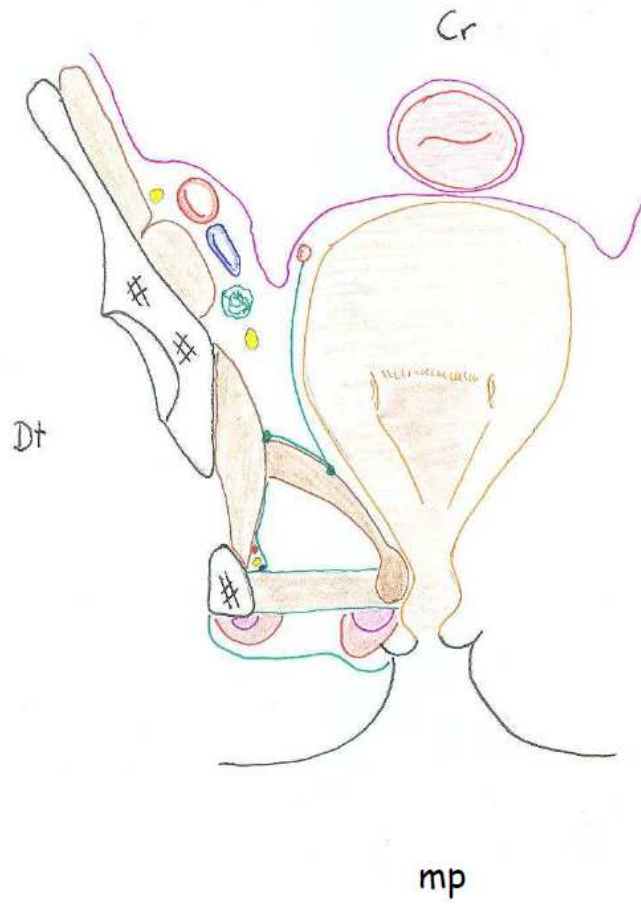

Rapports anatomiques de la vessie chez l'homme



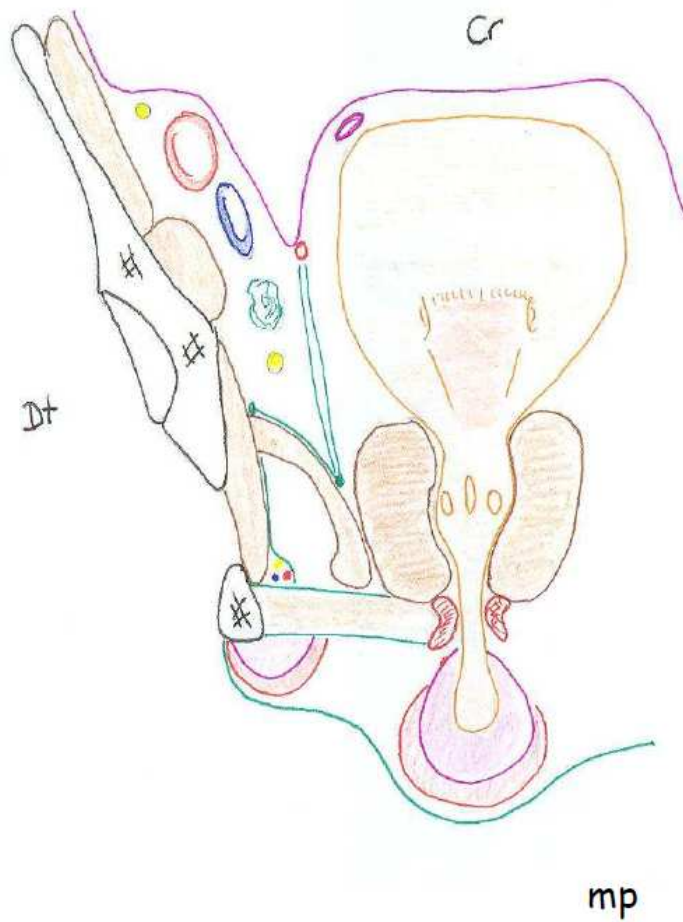

Rapport de la vessie chez la femme



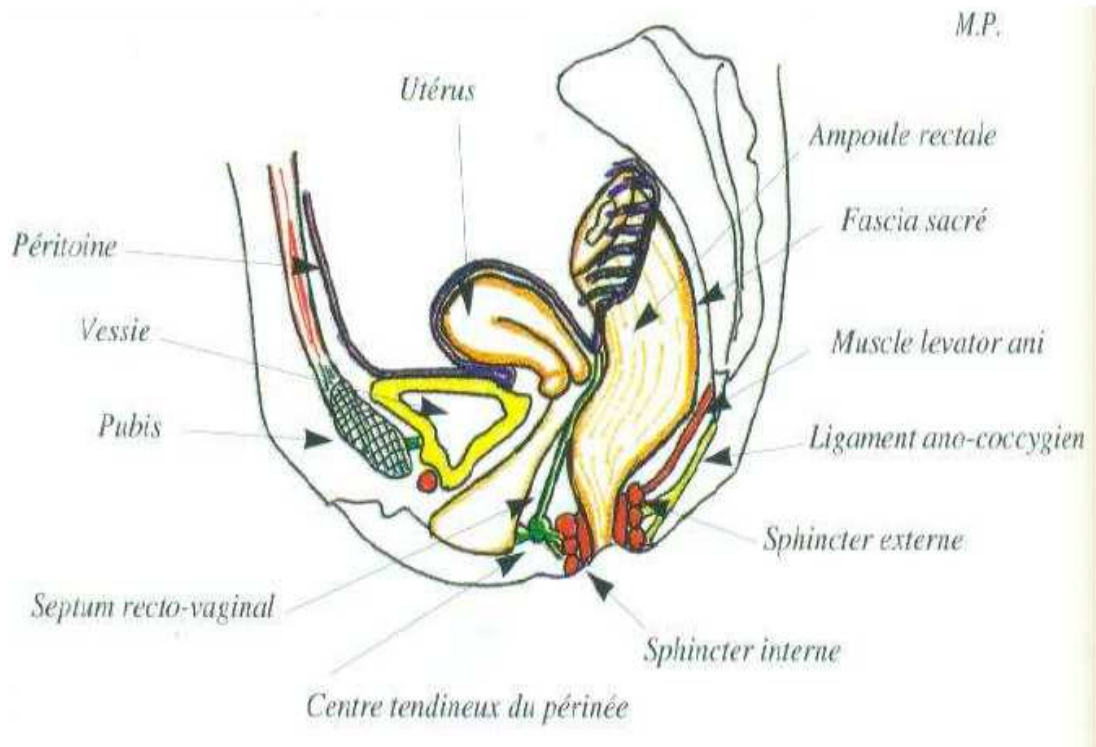

Rapports de la vessie chez l'homme



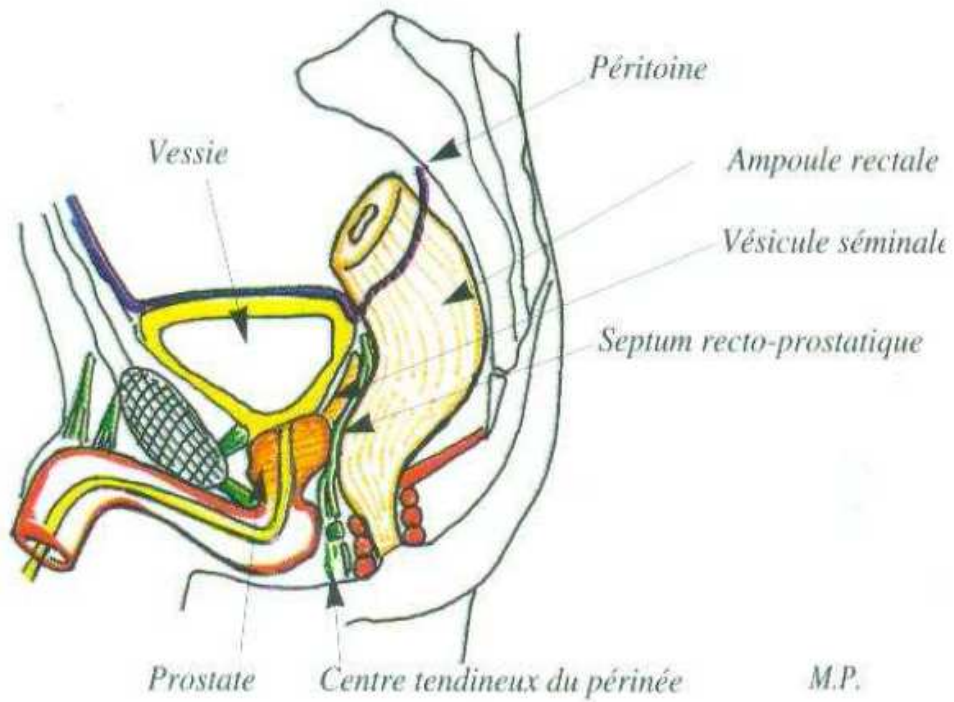

Organes génitaux masculins



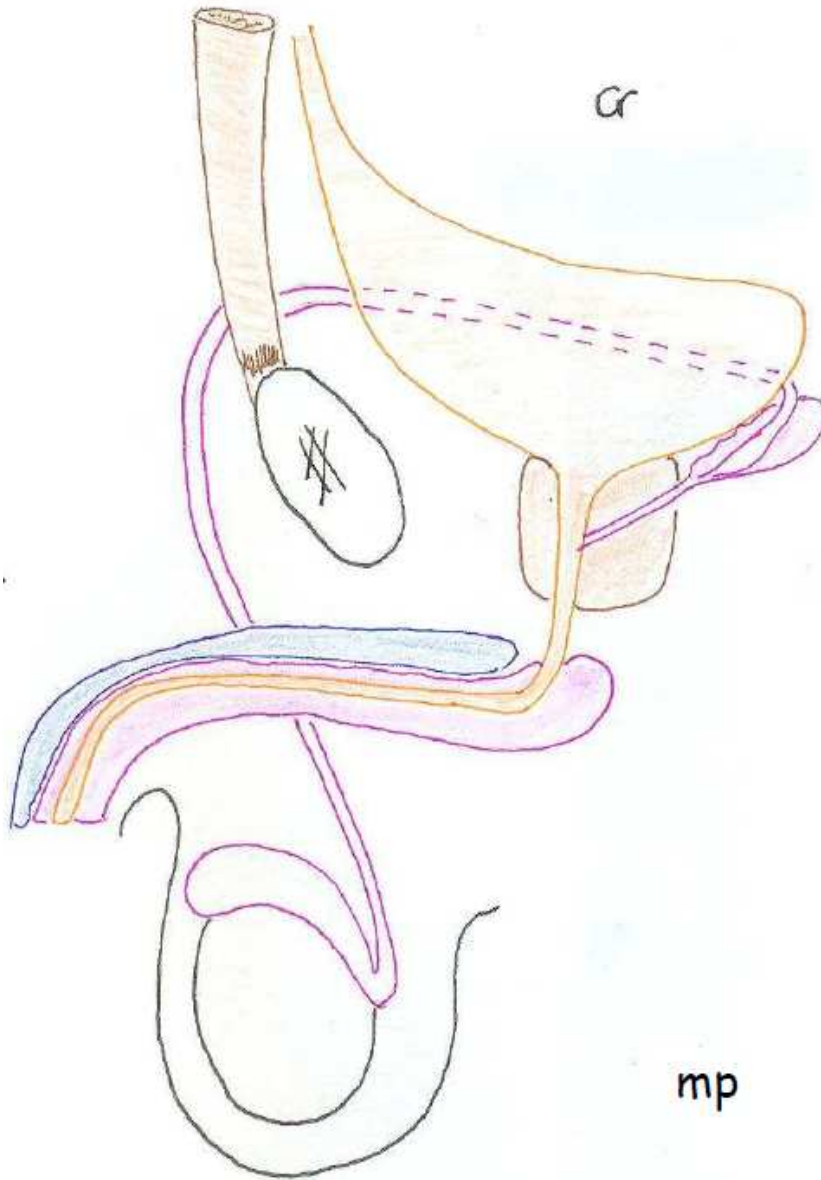

La prostate



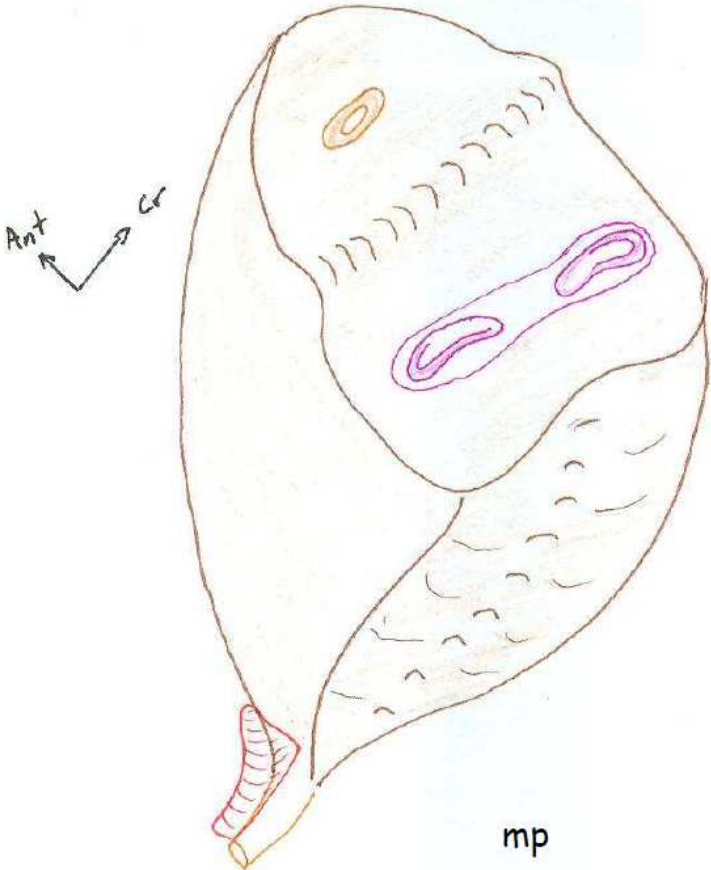

Vue interne de la prostate



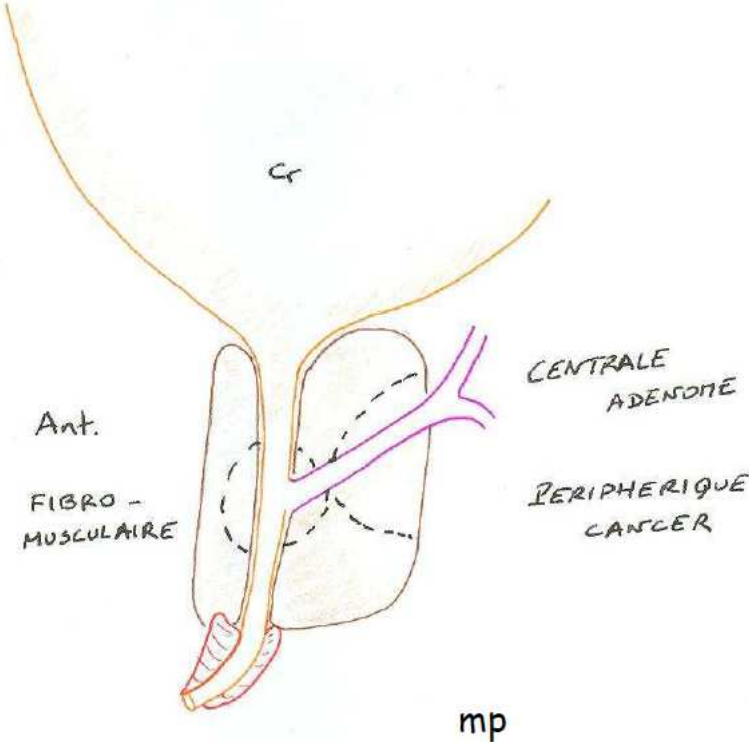

Rapports anatomiques de la prostate



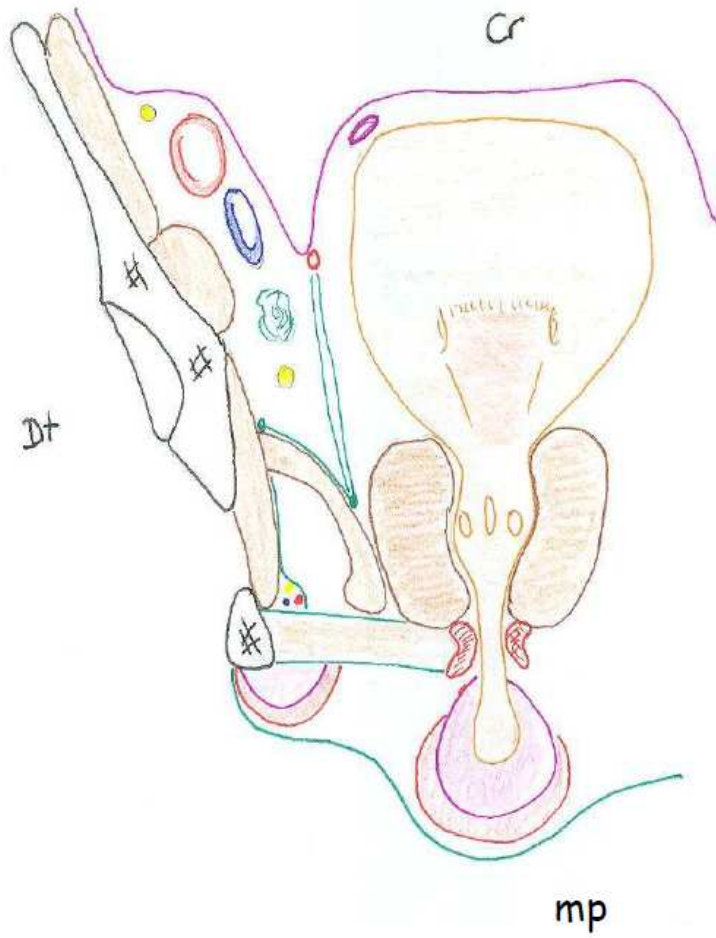

Les voies spermatiques



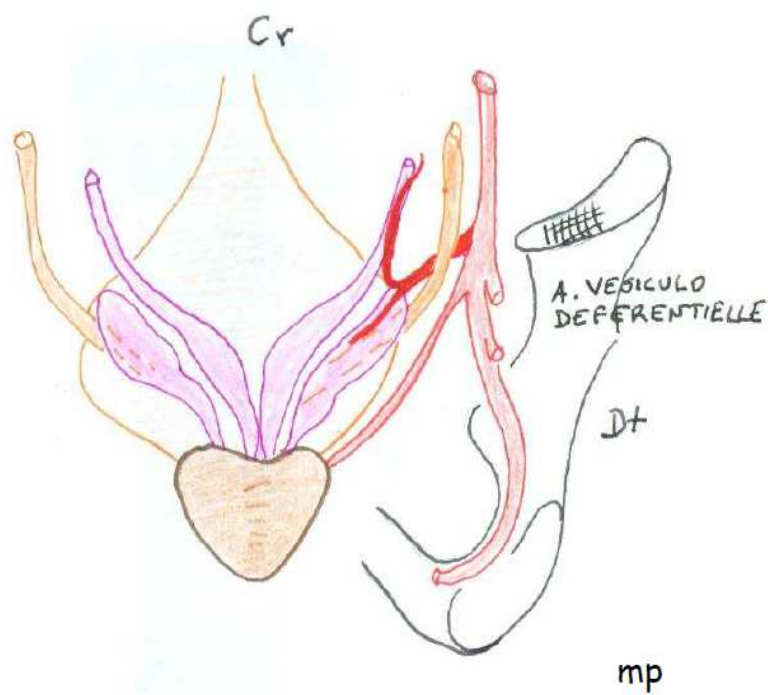

Organes génitaux féminins



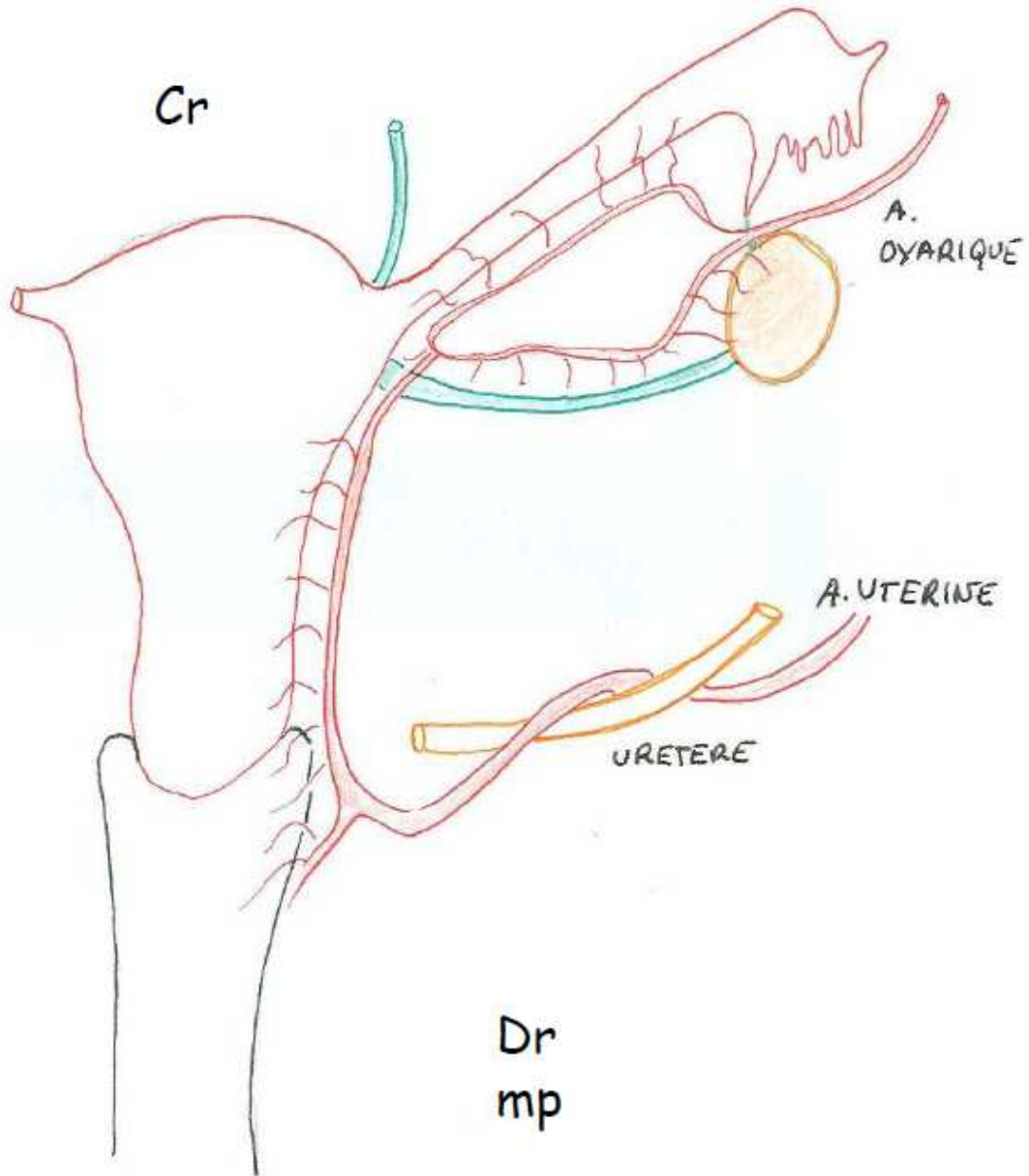

Utérus et vagin



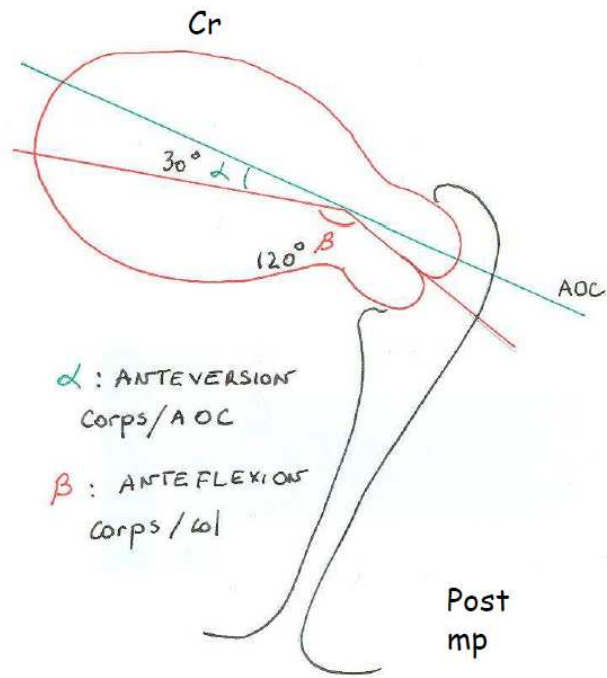

Utérus et vagin : vascularisation



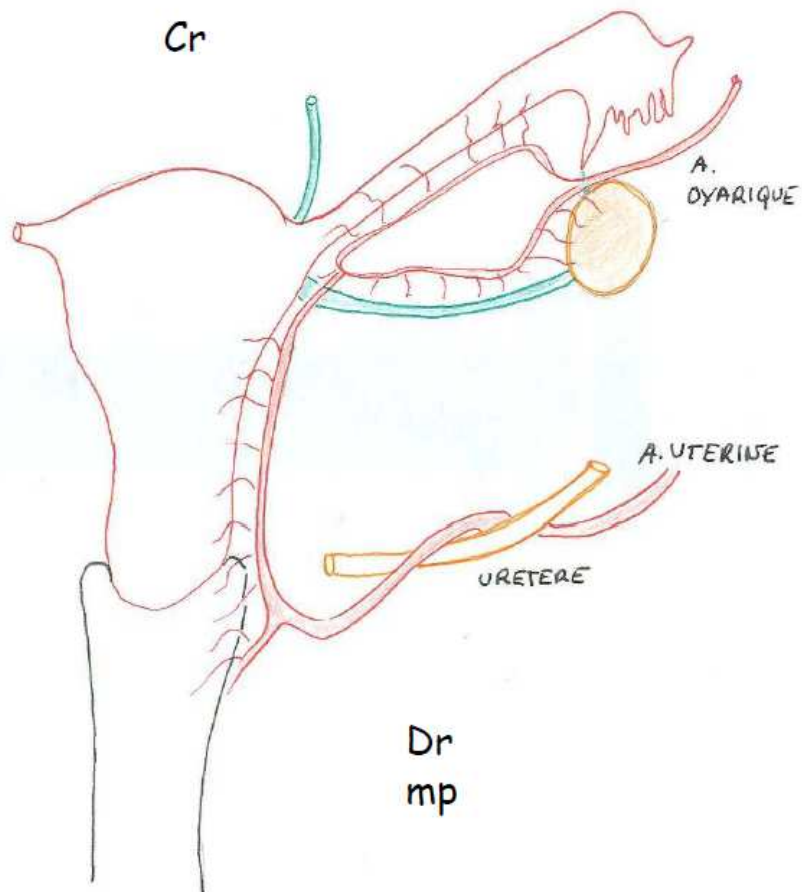

Le vagin

