Vue antérieure des muscles faciaux



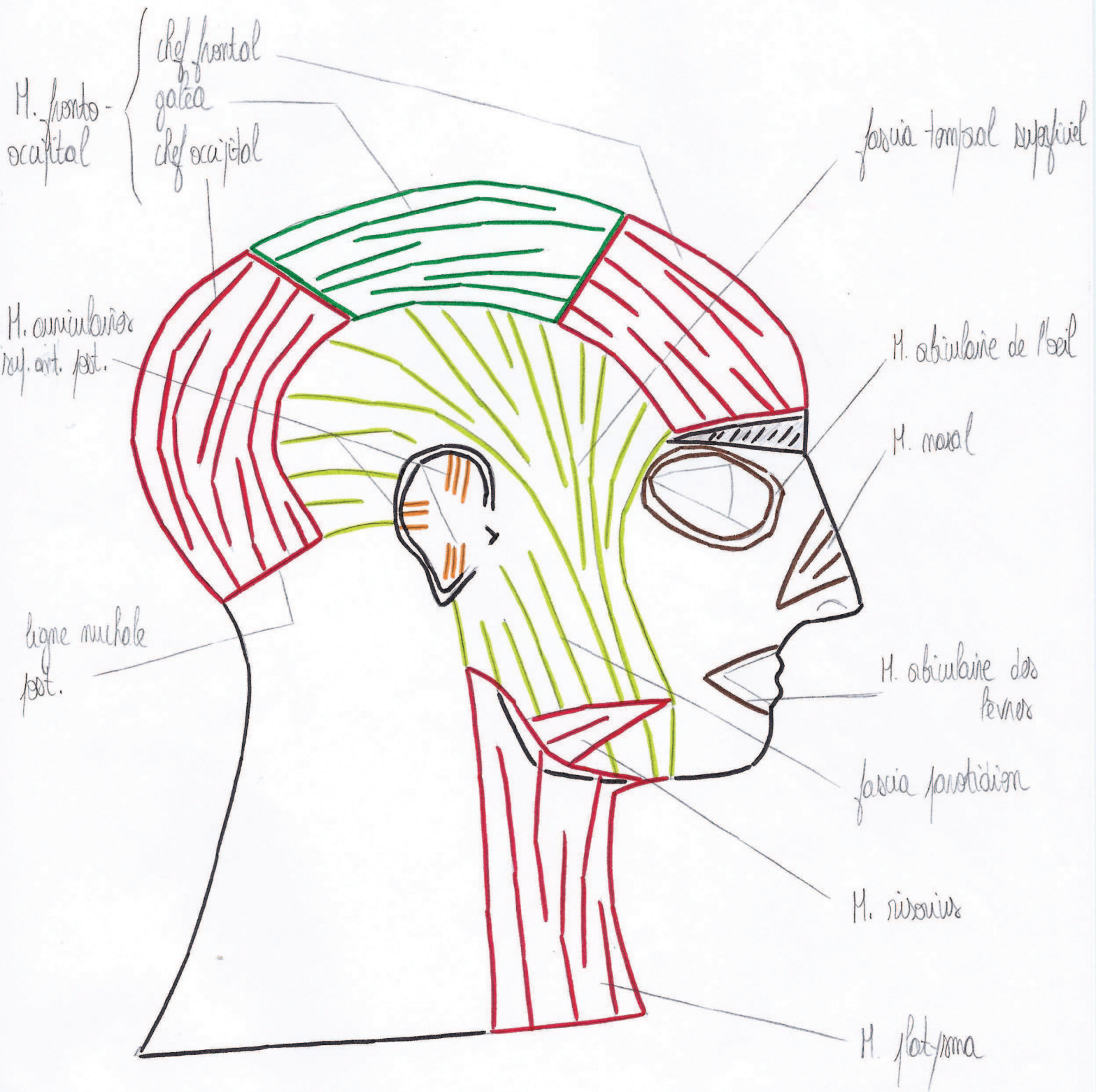

des muscles profonds de la face



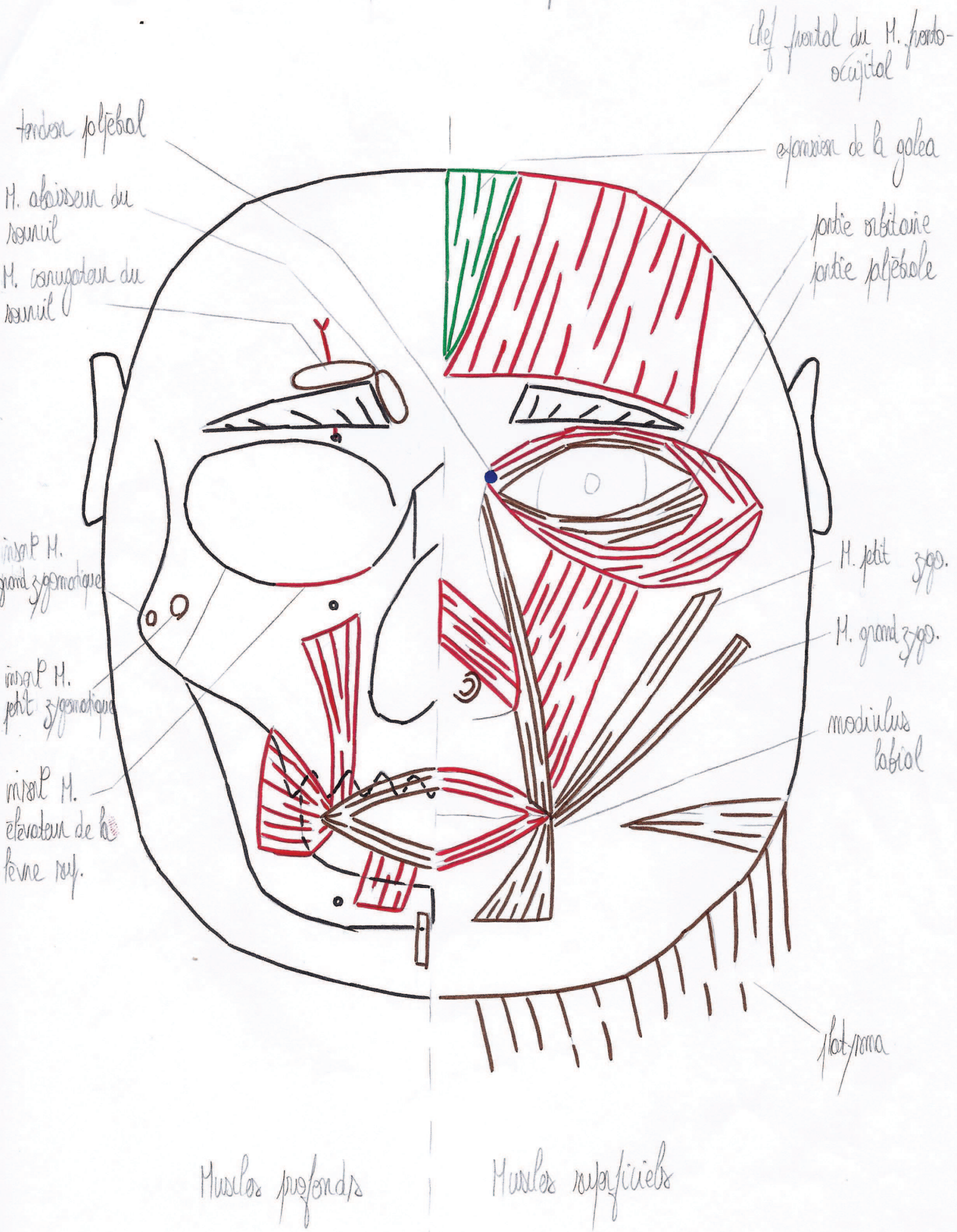

Muscles profonds

Muscles superficiels

des muscles masticateurs
(vue latérale)

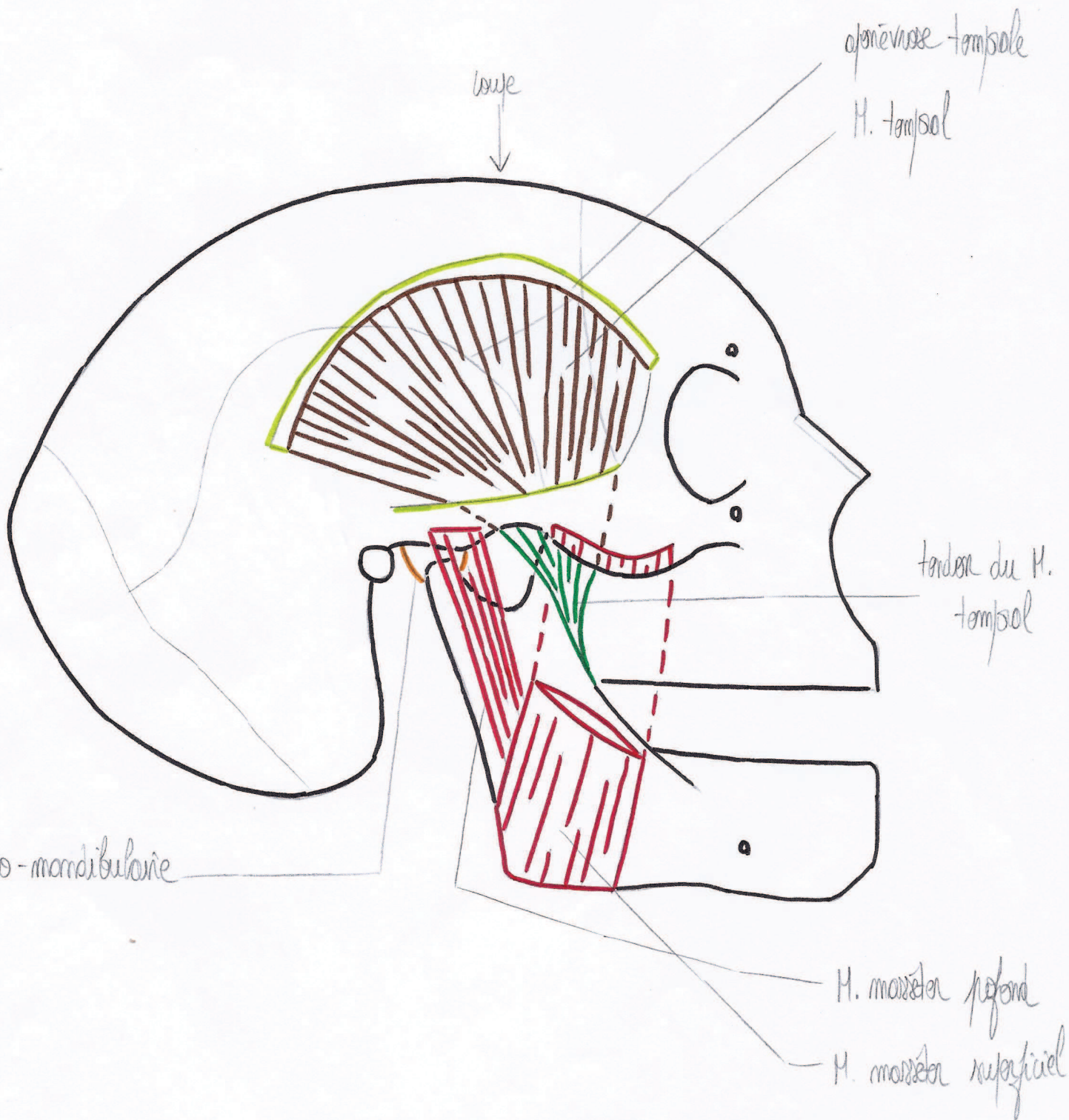

des muscles masticateurs

(vue postérieure)



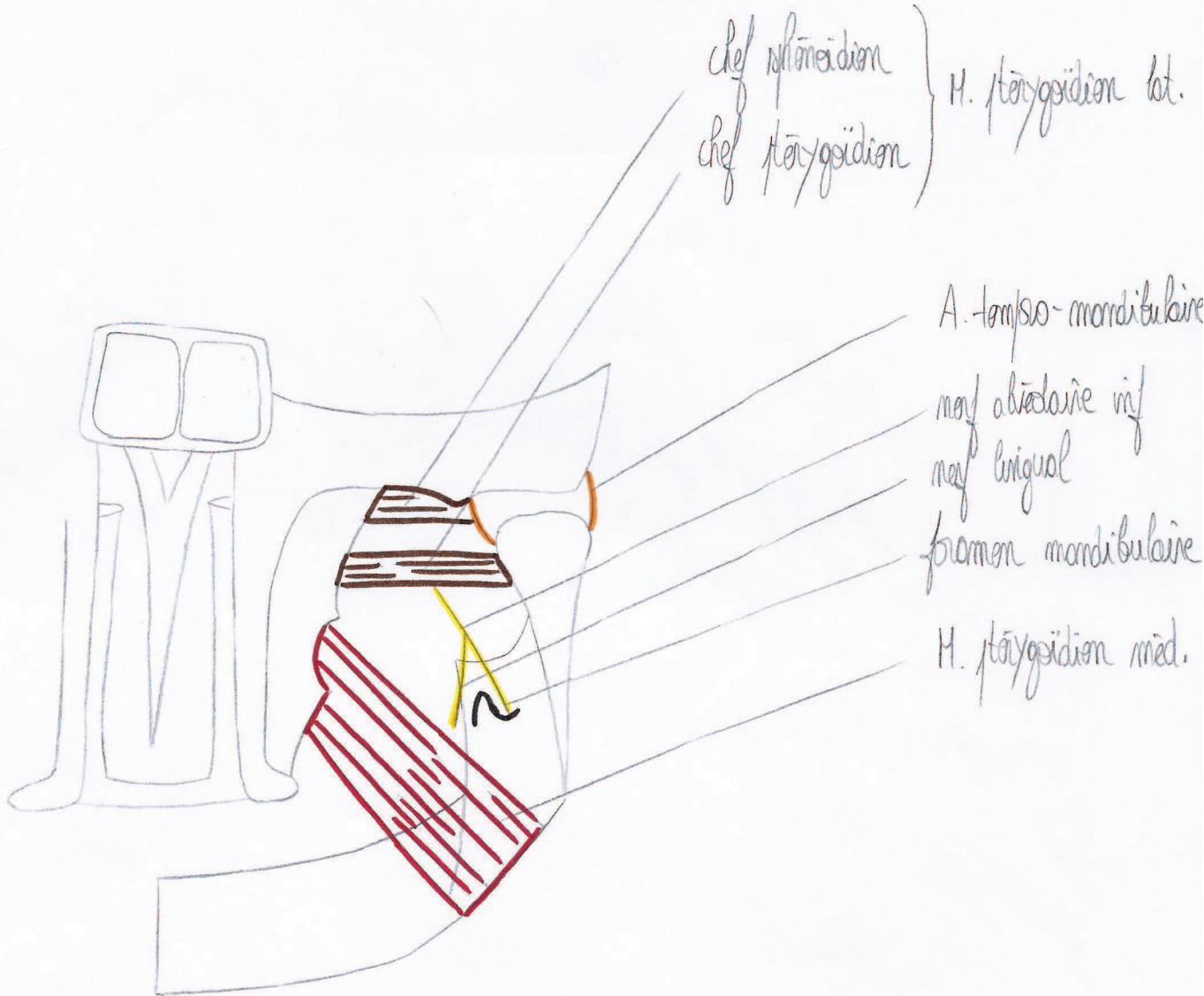

coupe coronale (frontale) de la tête



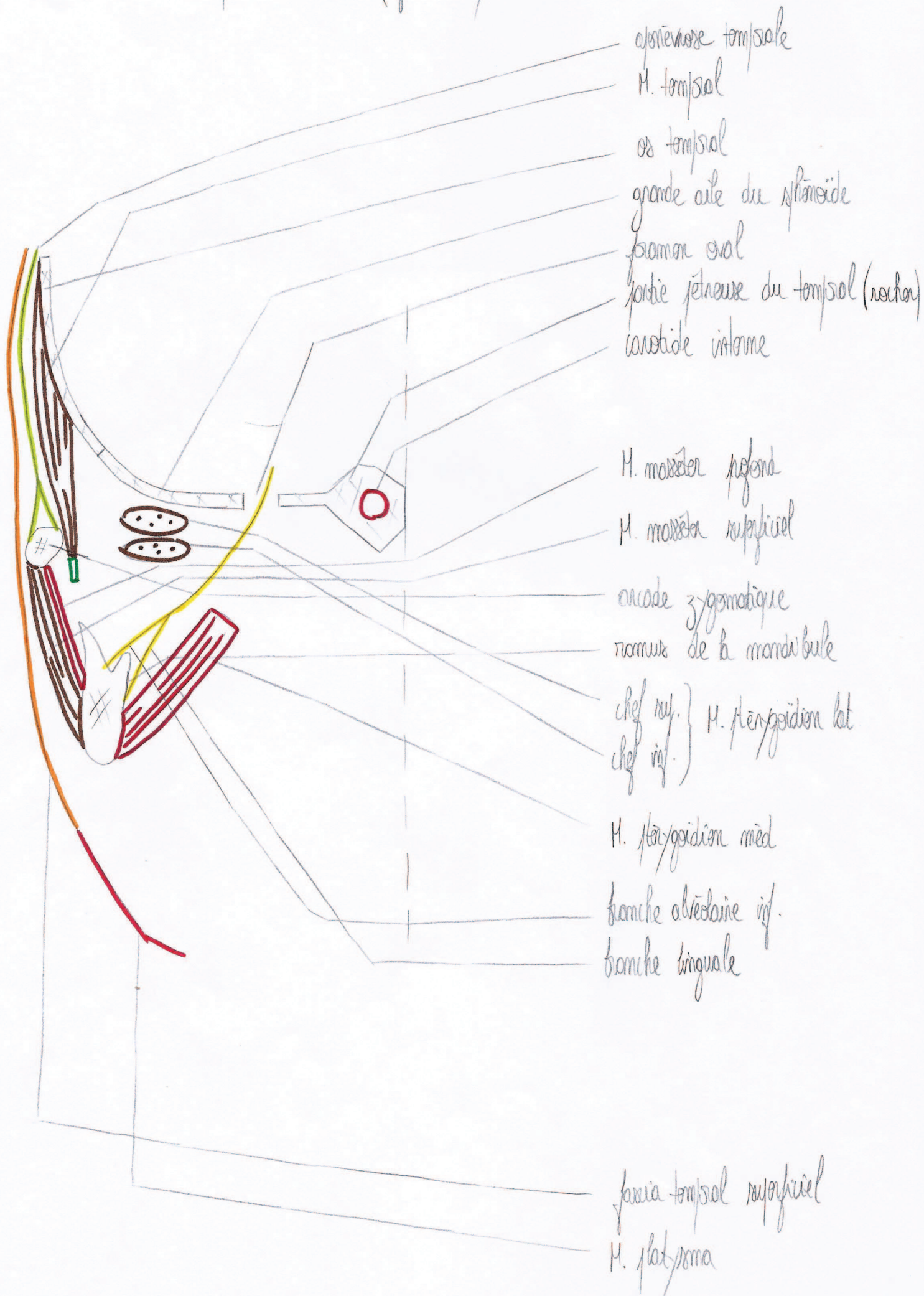

Coupe 2 au niveau du cou



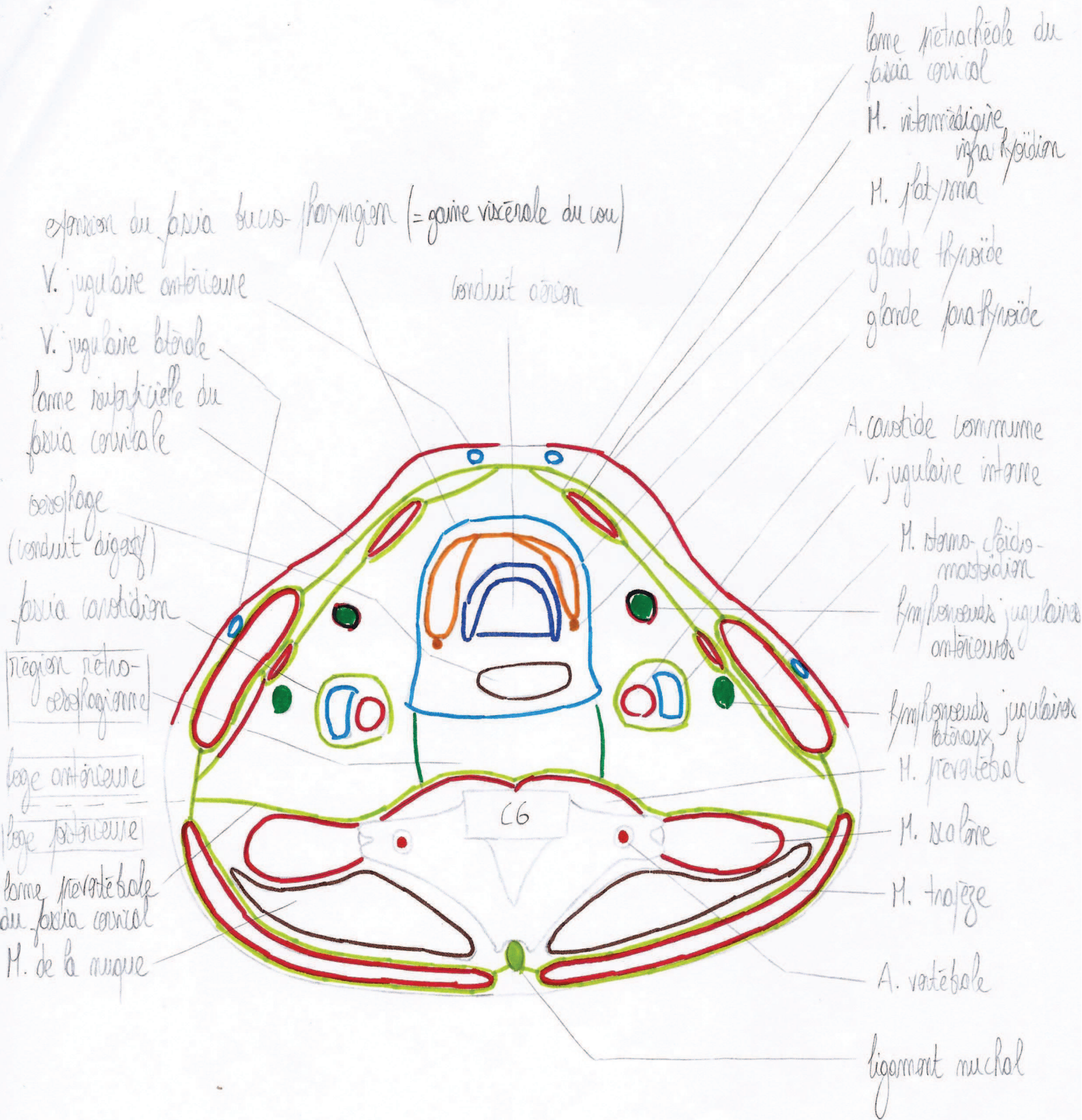

des muscles antéro latéraux
(vue latérale)



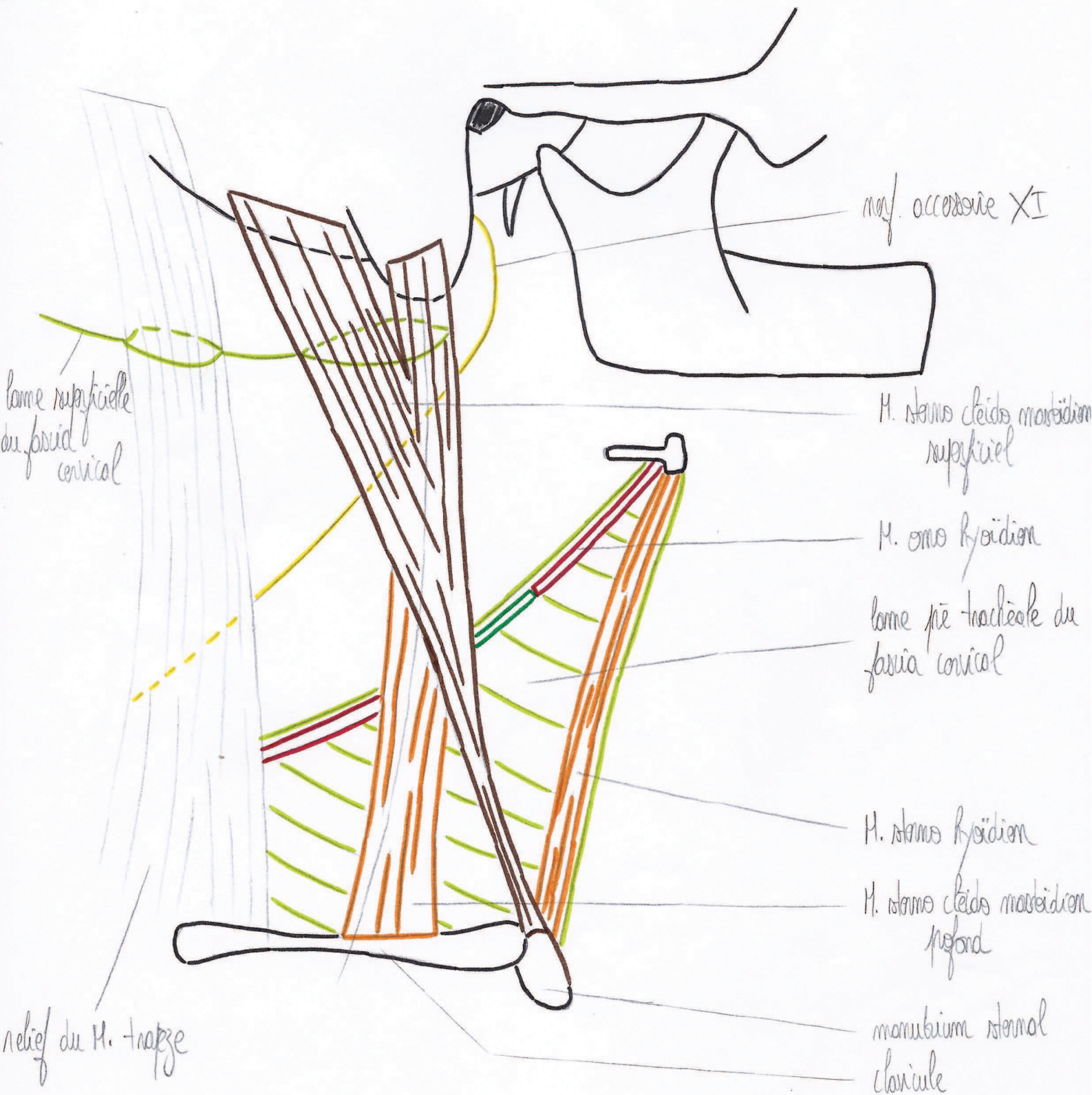

des muscles antérieurs latéraux
(vue antérieure)

